

Reproductive System

- Primary sex organs (gonads) testes and ovaries
 - Produce gametes (sex cells) sperm & ova
 - Secrete steroid sex hormones
 - · Androgens (males)
 - Estrogens and progesterone (females)
- Accessory reproductive organs ducts, glands, and external genitalia

© 2013 Pearson Education, Inc.

Reproductive System

- · Sex hormones play roles in
 - Development and function of reproductive organs
 - Sexual behavior and drives
 - Growth and development of many other organs and tissues

Male Reproductive System

- Testes (within scrotum) produce sperm
- Sperm delivered to exterior through system of ducts
 - Epididymis → ductus deferens → ejaculatory duct → urethra

© 2013 Pearson Education, Inc.

Male Reproductive System

- · Accessory sex glands
 - Seminal glands
 - Prostate

© 2013 Pearson Education, Inc

- Bulbo-urethral glands
- Empty secretions into ducts during ejaculation

Figure 27.1 Reproductive organs of the male, sagittal view.

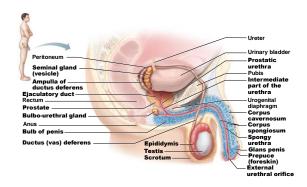

© 2013 Pearson Education, Inc

The Scrotum

- · Sac of skin and superficial fascia
 - Hangs outside abdominopelvic cavity
 - Contains paired testes
 - 3°C lower than core body temperature
 - Lower temperature necessary for sperm production

The Scrotum

- Temperature kept constant by two sets of muscles
 - Dartos muscle smooth muscle; wrinkles scrotal skin; pulls scrotum close to body
 - Cremaster muscles bands of skeletal muscle that elevate testes

© 2013 Pearson Education, Inc.

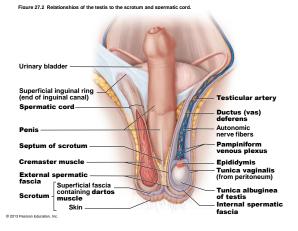

The Testes

- · Each surrounded by two tunics
 - Tunica vaginalis outer layer derived from peritoneum
 - Tunica albuginea inner layer; fibrous capsule
- Septa divide testis into ~250 lobules, each containing 1–4 seminiferous tubules site of sperm production

© 2013 Pearson Education, Inc.

Seminiferous Tubules

- Interstitial endocrine cells in soft tissue surrounding seminiferous tubules
- Produce androgens, e.g., testosterone
 Secrete it into interstitial fluid

The Testes

- Blood supply
 - Testicular arteries arise from abdominal aorta
 - Testicular veins arise from pampiniform venous plexus surrounding each testicular artery
 - · Cooler; absorb heat from testicular arteries
 - Keep testes cool
- Spermatic cord encloses nerve fibers, blood vessels, and lymphatics that supply testes

© 2013 Pearson Education, Inc.

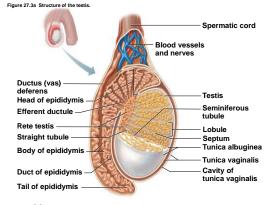

(a)

The Penis

- Penis consists of
 - Root and shaft that ends in glans penis
 - Prepuce, or foreskin—cuff of loose skin covering glans
 - Crura

© 2013 Pearson Education, Inc

© 2013 Pearson Education, Inc

 Proximal ends of corpora cavernosa surrounded by ischiocavernosus muscle; anchors penis to pubic arch

Circumcision

- Surgical removal of foreskin
- · 60% newborn boys in US circumcised
 - 15% in other parts of world
 - Some claim medically unnecessary
 - Studies show
 - 60% reduction in HIV risk
 - Reduced risk for other reproductive system infections

The Penis: Internally

- Spongy urethra and three cylindrical bodies of *erectile tissue* (spongy network of connective tissue and smooth muscle with vascular spaces)
 - Corpus spongiosum surrounds urethra and expands to form glans and bulb
 - Corpora cavernosa paired dorsal erectile bodies
- *Erection* erectile tissue fills with blood, causing penis to enlarge and become rigid

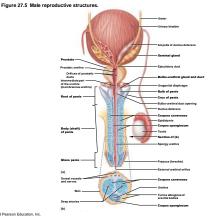

The Male Duct System

- · Ducts carry sperm from testes to body exterior
 - Epididymis
 - Ductus deferens
 - Ejaculatory duct
 - Urethra

© 2013 Pearson Education, Inc

© 2013 Pearson Education, Inc

© 2013 Pearson Education Inc

Epididymis

© 2013 Pearson Education, Inc

- · Head contains efferent ductules; superior aspect of testis; body and tail on posterolateral area of testis
- · Duct of the epididymis ~ 6 m in length - Microvilli (stereocilia) absorb testicular fluid and pass nutrients to stored sperm
- · Nonmotile sperm enter, pass slowly through (~ 20 days), become motile; can be stored several months
- · During ejaculation epididymis contracts, expelling sperm into ductus deferens

Ductus Deferens and Ejaculatory Duct

- Ductus deferens (vas deferens) ~ 45 cm
 - Passes through inguinal canal to pelvic cavity - Expands to form ampulla; joins duct of seminal vesicle to form ejaculatory duct
- · Smooth muscle in walls propels sperm from epididymis to urethra
- · Vasectomy cutting and ligating ductus deferens; nearly 100% effective form of birth control

5

Urethra

© 2013 Pearson Education, Inc

- Conveys both urine and semen (at different times)
- · Has three regions
 - Prostatic urethra surrounded by prostate
 - Intermediate part of the urethra (membranous urethra) – in urogenital diaphragm
 - Spongy urethra runs through penis; opens at external urethral orifice

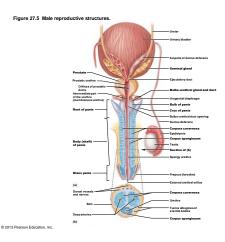

The Male Accessory Glands

- Paired seminal glands (seminal vesicles)
- Paired bulbo-urethral glands
- Prostate
- Produce bulk of semen
 Remainder sperm from testes

Accessory Glands: Seminal Glands

- On posterior bladder surface; smooth muscle contracts during ejaculation
- Produces viscous alkaline seminal fluid
 - Fructose, citric acid, coagulating enzyme (vesiculase), and prostaglandins
 - Yellow pigment fluoresces with UV light
 - 70% volume of semen
- Duct of seminal gland joins ductus deferens to form ejaculatory duct

© 2013 Pearson Education, Inc.

Accessory Glands: Prostate

- Encircles urethra inferior to bladder; size of peach pit; smooth muscle contracts during ejaculation
- · Secretes milky, slightly acid fluid
 - Contains citrate, enzymes, and prostatespecific antigen (PSA)
 - Role in sperm activation
 - Enters prostatic urethra during ejaculation
- 1/3 semen volume

© 2013 Pearson Education, Inc.

Prostate Disorders

- Prostatitis inflammatory disorders
 - Bacterial infection; acute and chronic; treated with antibiotics
- Benign prostatic hyperplasia
 - May be age-related; distorts urethra; treated with surgery, microwaves, drugs, balloon compression, radio-frequency radiation

© 2013 Pearson Education, Inc.

Prostate Disorders

- Prostate cancer
 - Second most common cause of cancer death in males
 - Digital exam screening, PSA levels
 - Biopsy if abnormal
 - Treated with surgery and sometimes radiation; castration; drugs
 - In clinical trials cryosurgery, chemotherapy, ultrasound, proton beam therapy

Accessory Glands: Bulbo-Urethral Glands (Cowper's Glands)

- · Pea-sized glands inferior to prostate
- Produce thick, clear mucus during sexual arousal
 - Lubricate glans penis
 - Neutralize traces of acidic urine in urethra

© 2013 Pearson Education, Inc.

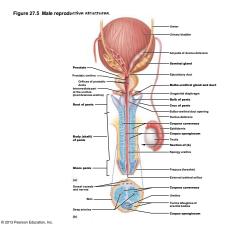

Semen

- Milky-white mixture of sperm and accessory gland secretions
 - 2–5 ml semen ejaculated, contains 20–150 million sperm/ml
- Contains fructose for ATP production; protects and activates sperm; facilitates sperm movement
- Alkaline → neutralizes acidity of male urethra and female vagina → enhanced motility

© 2013 Pearson Education, Inc

Semen Functions

- Prostaglandins decrease viscosity of mucus in cervix; stimulate reverse peristalsis in uterus
- Hormone relaxin, enzymes \rightarrow sperm motility
- · Contains ATP for energy
- · Suppresses female immune response
- Antibacterial action
- Clotting factors coagulate semen initially to prevent draining out; then liquefied by fibrinolysin → sperm begin journey

Male Sexual Response

Erection

© 2013 Pearson Education, Inc

- Arterioles normally constricted
- Sexual excitement causes CNS activation of parasympathetic neurons
- → nitric oxide (NO) release → local vascular smooth muscle relaxation
- → arterioles dilate → corpora cavernosa expands, retards venous drainage
- \rightarrow engorgement of erectile tissues with blood
- → enlargement and stiffening of penis

© 2013 Pearson Education, Inc.

8

Male Sexual Response

Ejaculation

- Propulsion of semen from male duct system
- Sympathetic spinal reflex
 - Bladder sphincter muscle constricts, preventing expulsion of urine
 - Ducts and accessory glands contract and empty their contents
 - Bulbospongiosus muscles undergo rapid series of contractions → expulsion of semen at ~ 500 cm/s (close to 11 mph)
- Ejaculatory event climax (orgasm)

© 2013 Pearson Education, Inc.

Homeostatic Imbalance

- Erectile dysfunction
 - Parasympathetic nerves of penis release too little NO
 - Causes alcohol, drugs, hormones, blood vessel or nervous system problems, incompetent venous valves fail to retain blood in penis
 - New drugs (Viagra, Cialis) potentiate existing NO effects

© 2013 Pearson Education, Inc.

Figure 27.6 Comparison of mitosis

Spermatogenesis

© 2013 Pearson Education, Inc

- Sperm (spermatozoa) production in seminiferous tubules
- Most body cells have 46 chromosomes diploid chromosomal number (2n)
 - Two sets (23 pairs) of chromosomes
 - One maternal, one paternal homologous chromosomes
 - Gametes have 23 chromosomes haploid chromosomal number (n)
 - Only one member of homologous pair

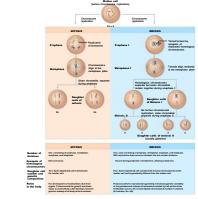

er cell with a diploid number (2*n*) of 4.

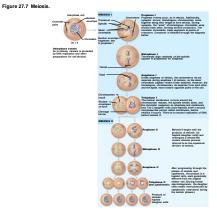

Spermatogenesis

- Spermatogenic cells give rise to sperm
 - Mitosis of spermatogonia (stem cell) forms two spermatocytes
 - Meiosis

© 2013 Pearson Education, Inc

- Spermatocytes → secondary spermatocytes → spermatids
- Spermiogenesis
 - Spermatids become sperm

© 2013 Pearson Education, Inc.

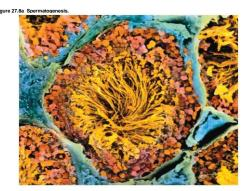

(a) Scanning electron micrograph of a cross-sectional view of a seminiferous tubule (165x)

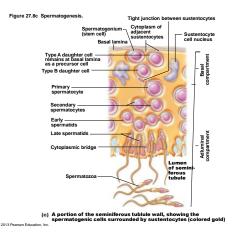

Mitosis of Spermatogonia

- Spermatogenesis begins at puberty
- Spermatogonia

© 2013 Pearson Education, Inc.

- Stem cells in contact with epithelial basal lamina
- Each mitotic division \rightarrow one type A daughter cell and one type B daughter cell

Mitosis of Spermatogonia

- Type A cells maintain germ cell line at basal lamina
- Type B cells move toward lumen and develop into primary spermatocytes

 Figure 27.85 Spermatogenesis.
 Beal lamite

 Image: constraint of the spectra constraint of the s

 Golgi apparatus

 () G

mation of a spermatid into a functional sperm

© 2013 Pearson Education, Inc

Figure 27.9 Spermioger

Spermatogenesis

© 2013 Pearson Education, Inc

© 2013 Pearson Education. Inc

- Takes 64 72 days if conditions hospitable
- Pressure of testicular fluid pushes immotile sperm into epididymis → motility and fertilizing power

Homeostatic Imbalance

- Infertility
 - Gradual decline in male fertility past 50 years
 - Xenobiotics (alien molecules) may be cause
 - Environmental toxins, PVCs, phthalates, pesticides, herbicides, compounds with estrogenic effects, antibiotics, radiation, lead, marijuana
 - Also, lack of selenium, excessive alcohol, lack of specific Ca²⁺ channel, anatomical obstructions, hormonal imbalances, oxidative stress, fevers, hot tubs

© 2013 Pearson Education, Inc.

Hormonal Regulation of Male Reproductive Function

- Sequence of hormonal regulatory events involving hypothalamus, anterior pituitary gland, and testes
 - Hypothalamic-pituitary-gonadal (HPG) axis
 - Regulates production of gametes and sex hormones through 3 interacting sets of hormones
 - GnRH indirectly stimulates testes via FSH & LH
 - FSH & LH directly stimulate testes
 - Testosterone & inhibin negative feedback on hypothalamus and anterior pituitary

HPG Axis

- Testosterone → sex organ maturation, development/maintenance secondary sex characteristics, libido
- Rising testosterone levels → feedback inhibition on hypothalamus to inhibit GnRH and on pituitary to inhibit gonadotropin release
- Inhibin (released when sperm count high) inhibits GnRH and FSH release

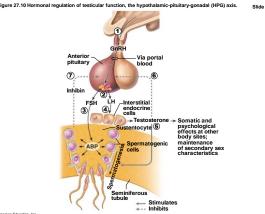

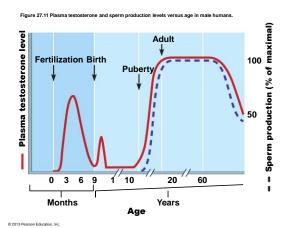

2013 Pearson Education, Inc.

Female Reproductive Anatomy

- · Ovaries female gonads
 - Produce female gametes (ova)
 - Secrete female sex hormones, estrogen (estradiol, estrone, estriol) and progesterone
- · Accessory ducts include
 - Uterine tubes
 - Uterus
 - Vagina

Female Reproductive Anatomy

- Internal genitalia in pelvic cavity
 - Ovaries
 - Uterine tubes
 - Uterus
 - Vagina
- External genitalia
 - External sex organs

© 2013 Pearson Education, Inc.

Figure 27.12 Internal organs of the female reproductive system, midsagittal section.

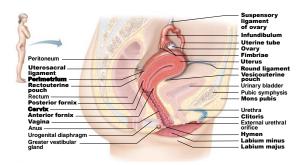

© 2013 Pearson Education, Inc.

Figure 27.14 Internal reproductive organs of a female, posterior view.

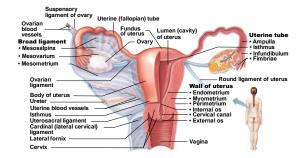

© 2013 Pearson Education, Inc

Figure 27.13 Photomicrograph of a mammalian ovary showing follicles in different developmental phases.

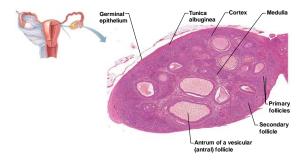

Female Duct System

- Ducts have no contact with ovary

 Oocyte cast into peritoneal cavity; some lost there
- · Uterine (fallopian) tubes or oviducts
- Uterus
- Vagina

© 2013 Pearson Education, Inc.

Homeostatic Imbalance

Ectopic pregnancy

- Oocyte fertilized in peritoneal cavity or distal uterine tube begins developing there
 - · Normally abort naturally with substantial bleeding
- Pelvic inflammatory disease (PID)
 - Spread of infection from reproductive tract to peritoneal cavity
 - May cause scar tissue → infertility

Homeostatic Imbalance

- Cervical cancer
 - 450,000 women worldwide each year killing half
 - Most common between 30 50
 - Risks frequent cervical inflammations, STIs, multiple pregnancies
 - Papanicolaou (Pap) smear for detection
 Every two years 21 30; every year > 30; discontinue at 65 if negative for 10 years

© 2013 Pearson Education, Inc.

Homeostatic Imbalance

- · Pap smear results inconclusive
 - Test for human papillomavirus cause of most cervical cancers
- Gardasil three-dose vaccine; protects against HPV
 - Recommended for 11- and 12-year-old girls

Vagina

© 2013 Pearson Education, Inc.

© 2013 Pearson Education, Inc

- Layers of wall
 - Fibroelastic adventitia
 - Smooth muscle muscularis
 - Stratified squamous mucosa with rugae
- Dendritic cells in mucosa may provide route for HIV transmission
- Mucosa near vaginal orifice forms incomplete partition called **hymen** – ruptures with intercourse
- Vaginal fornix upper end of vagina surrounding cervix

Figure 27.16a The external genitalia (vulva) of the female

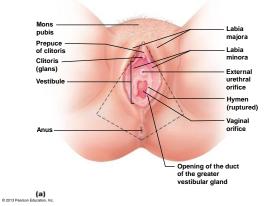

External Genitalia (Vulva or Pudendum)

- Mons pubis fatty area overlying pubic symphysis
- Labia majora hair-covered, fatty skin folds
 - Counterpart of male scrotum
- Labia minora skin folds lying within labia majora
 - Join at posterior end of vestibule → fourchette
 - Vestibule recess within labia minora

© 2013 Pearson Education, Inc.

External Genitalia

- Greater vestibular glands
 - Flank vaginal opening
 - Homologous to bulbo-urethral glands
 - Release mucus into vestibule for lubrication

External Genitalia

- Clitoris anterior to vestibule
 - Glans of the clitoris exposed portion
 - Prepuce of the clitoris hoods glans
 - Counterpart of penis
- Perineum
 - Diamond-shaped region between pubic arch and coccyx
 - Bordered by ischial tuberosities laterally

© 2013 Pearson Education, Inc.

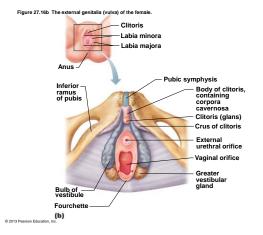

Mammary Glands

- Modified sweat glands consisting of 15–25
 Iobes
- Function in milk production
- Areola pigmented skin surrounding nipple
- Suspensory ligaments attach breast to underlying muscle
- Lobules within lobes contain glandular **alveoli** that produce milk

© 2013 Pearson Education, Inc.

Mammary Glands

- Milk → lactiferous ducts → lactiferous sinuses → open to outside at nipple
- · Breast size due to amount of fat deposits

Figure 27.17 Structure of lactating mammary glands.

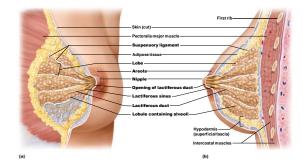

Breast Cancer

© 2013 Pearson Education, Inc.

- Invasive breast cancer most common malignancy, second most common cause of cancer death in U.S. women
- 13% will develop condition

Breast Cancer

- Usually arises from epithelial cells of smallest ducts; eventually metastasize
- · Risk factors include
 - Early onset of menstruation and late menopause
 - No pregnancies or first pregnancy late in life
 - No or short periods of breast feeding
 - Family history of breast cancer
- 70% of women with breast cancer have no known risk factors

© 2013 Pearson Education, Inc.

© 2013 Pearson Education, Inc.

Breast Cancer

- 10% due to hereditary defects, including mutations to genes BRCA1 and BRCA2
 - 50 80% develop breast cancer
 - Greater risk of ovarian cancer as well

Breast Cancer: Treatment

- Radical mastectomy removes breast, all underlying muscles, fascia, associated lymph nodes
- Lumpectomy excises only cancerous lump
- Simple mastectomy removes only breast tissue, sometimes some axillary lymph nodes
- Some have breast reconstruction

Figure 27.18 Mammograms.



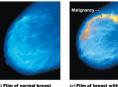

(a) Mammogram procedure

(b) Film of normal breast

Physiology of the Female Reproductive System

- Always assumed females total supply of eggs determined at birth
- New evidence stem cells can arise from epithelial cells at ovary surface
- May overturn previous assumption

© 2013 Pearson Education, Inc

Mitosis

Figure 27.19 Events of oogene

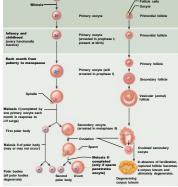

© 2013 Pearson Education, Inc

Comparison of Oogenesis and Spermatogenesis

- Spermatogenesis \rightarrow 4 viable sperm
- Spermatogenesis error rate of 3-4%
- Oogenesis → 1 viable gamete; 3 polar bodies
- Oogenesis error rate of 20%
- Unequal divisions ensure oocyte has ample nutrients for 6-7 day journey to uterus
- · Polar bodies degenerate and die

Ovarian Cycle

© 2013 Pearson Education, Inc

- Monthly series of events associated with maturation of egg
- Two consecutive phases (in 28-day cycle)
 - Follicular phase period of follicle growth (days 1–14)
 - Ovulation occurs midcycle
 - Luteal phase period of corpus luteum activity (days 14–28)

Ovarian Cycle

© 2013 Pearson Education, Inc

- Only 10 15% women have 28-day cycle
- · Follicular phase varies
- Luteal phase constant always 14 days from ovulation to end of cycle

Figure 27.20 Schematic and microscopic views of the ovarian cycle: development and fate of ovarian Side 1



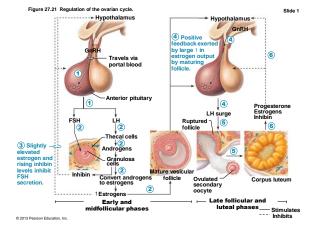

Figure 27.22a Correlation of anterior pituitary and ovarian hormones with structural changes of the ovary and uterus

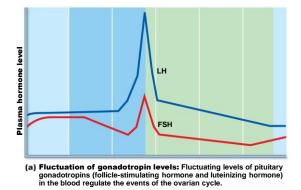

© 2013 Pearson Education, Inc

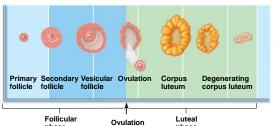

Figure 27.22b Correlation of anterior pituitary and ovarian hormones with structural changes of the ovary and uterus.

phase Olucitian Dvulation Dvulation phase (Day 14) phase (Day 14)

(b) Ovarian cycle: Structural changes in the ovarian follicles during the ovarian cycle are correlated with (d) changes in the endometrium of the uterus during the uterine cycle.

The Uterine (Menstrual) Cycle

- Cyclic changes in endometrium in response to fluctuating ovarian hormone levels
- · Three phases
 - Days 1-5 menstrual phase
 - Days 6-14 proliferative (preovulatory) phase
 - Days 15–28 secretory (postovulatory) phase (constant 14-day length)

Uterine Cycle

Menstrual phase (Days 1 - 5)

- Ovarian hormones at lowest levels
- Gonadotropins beginning to rise
- Stratum functionalis shed; menstrual flow (blood and tissue) 3 - 5 days
- By day 5 growing ovarian follicles produce more estrogen

Uterine Cycle

- Proliferative phase (Days 6 14)
 - Rising estrogen levels prompt generation of new stratum functionalis layer; increased synthesis of progesterone receptors in endometrium; glands enlarge and spiral arteries increase in number
 - Normally thick, sticky cervical mucus thins in response to rising estrogen (allows sperm passage)
 - Ovulation occurs at end of proliferative phase

© 2013 Pearson Education, Inc

Figure 27.22c Correlation of anterior pituitary and ovarian hormones with structural changes of the ovary and uterus.



(c) Fluctuation of ovarian hormone levels: Fluctuating levels of ovarian hormones (estrogens and progesterone) cause the endometrial changes of the uterine cycle. The high estrogen levels are also responsible for the LH/FSH surge in (a).

Endometria Blood vessels glands Menstrual flow Functional layer Basal lave 25 10 20 Days 15 28 Menstrual phase Proliferative Secretory phase

Figure 27.22d Correlation of anterior pituitary and ovarian hormones with structural changes of the ovary and uterus

 (d) The three phases of the uterine cycle:

 Menstrual: The functional layer of the endometrium is shed.
 Proliferative: The functional layer of the endometrium is rebuilt.
 Secretory: Begins immediately after ovulation. Enrichment of the blood supply and glandular secretion of nutrients prepare the endometrium to the endometrium receive an embryo.

both the menstrual and proliferative phases occur before ovulation, and together they correspond to the follicular phase of the ovarian cycle. The secretory phase corresponds in time to the luteal phase of the ovarian cycle.

© 2013 Pearson Education, In:

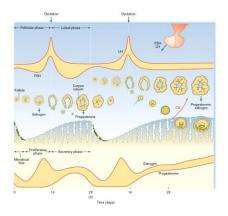

Effects of Estrogens

- Promote oogenesis and follicle growth in ovary
- Exert anabolic effects on female reproductive tract
- Support rapid but short-lived growth spurt at puberty

Effects of Estrogens

- Induce secondary sex characteristics
 - Growth of breasts
 - Increased deposit of subcutaneous fat (hips and breasts)
 - Widening and lightening of pelvis

Effects of Estrogens

- Metabolic effects (not true secondary sex characteristics)
 - Maintain low total blood cholesterol and high HDL levels
 - Facilitate calcium uptake

© 2013 Pearson Education, Inc.

© 2013 Pearson Education, Inc.

Effects of Progesterone

- Progesterone works with estrogen to establish and regulate uterine cycle
- Promotes changes in cervical mucus
- Effects of placental progesterone during pregnancy
 - Inhibits uterine motility
 - Helps prepare breasts for lactation

Sexually Transmitted Infections (STIs)

- Also called sexually transmitted diseases (STDs) or venereal diseases (VDs)
- U.S. highest rates of infection among developed countries
- · Latex condoms help prevent spread
- Single most important cause of reproductive disorders

© 2013 Pearson Education, Inc.

Gonorrhea

- · Commonly called "the clap"
- Bacterial infection of mucosae of reproductive and urinary tracts
- Spread by contact with genital, anal, and pharyngeal mucosae
- Number of cases in U.S. declining

Gonorrhea

© 2013 Pearson Education, Inc

- Signs and symptoms
 - Males
 - Urethritis, painful urination, discharge of pus
 - Females
 - 20% display no signs or symptoms
 - Abdominal discomfort, vaginal discharge, or abnormal uterine bleeding
 - Can result in pelvic inflammatory disease and sterility
- Treatment antibiotics, but resistant strains becoming prevalent

© 2013 Pearson Education, Inc.

Syphilis

© 2013 Pearson Education, Inc

- Bacterial infection transmitted sexually or contracted congenitally
 - Infected fetuses stillborn or die shortly after birth
- Infection asymptomatic for 2–3 weeks
- Painless *chancre* appears at site of infection; disappears in few weeks

Syphilis

- If untreated, secondary signs appear several weeks later for 3–12 weeks, then disappear
 - Pink skin rash, fever, and joint pain
- Latent period may or may not progress to tertiary syphilis, characterized by gummas (lesions of CNS, blood vessels, bones, and skin)
- Treatment penicillin

© 2013 Pearson Education, Inc

Chlamydia

- Most common bacterial STI in United States
- Responsible for 25–50% of all diagnosed cases of pelvic inflammatory disease
- Symptoms urethritis; penile and vaginal discharges; abdominal, rectal, or testicular pain; painful intercourse; irregular menses
- Can cause arthritis and urinary tract infections in men; sterility in women; newborns contract in birth canal → trachoma (painful eye infection), respiratory tract inflammation
- Treatment tetracycline

Trichomoniasis

© 2013 Pearson Education, Inc.

- Most common curable STI in active young women in U.S.
- Parasitic infection; easily, inexpensively treated
- Yellow-green vaginal discharge with strong odor; some symptomless

© 2013 Pearson Education, Inc.

25

Viral Infections

Genital warts

- Caused by human papillomavirus (HPV)
- Second most common STI in United States
- Increased risk of cancers in infected body regions
 - Linked to 80% cases of invasive cervical cancer; most strains do not cause cancer
- Treatment difficult; controversial

Viral Infections

Genital herpes

- Caused by herpes simplex virus 2
- Characterized by latent periods and flare-ups
 - Congenital herpes can cause malformations of fetus
- Treatment acyclovir and other antiviral drugs

© 2013 Pearson Education, Inc.

© 2013 Pearson Education, Inc.

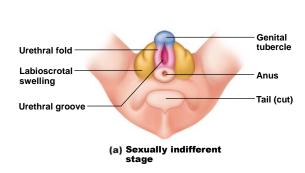

Figure 27.24a Development of homologous structures of the external genitalia in both sexes.

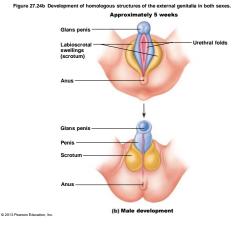

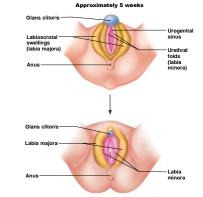

structures of the ext

alia in hoth

Development Aspects: Descent of the Gonads

About two months before birth

© 2013 Pearson Education, Inc

- Testosterone stimulates migration of testes toward scrotum
- **Gubernaculum** fibrous cord from each testis to scrotum or from ovary to labium majus; guides descent
- Ovaries also descend, but stopped by broad ligament at pelvic brim



Figure 27.24c Development of h

(c) Female development

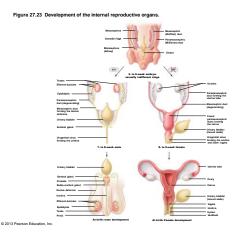

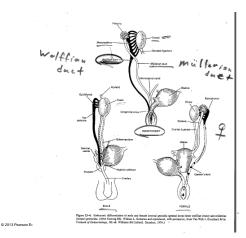

Development Aspects: Puberty

- FSH and LH elevated at birth but drop and remain low during prepubertal years
- Reproductive organs grow to adult size and become functional **puberty**
- Occurs in response to rising levels of gonadal hormones
- · Secondary sex characteristics appear
- · Earliest time that reproduction is possible

Menopause

© 2013 Pearson Education, Inc

- Has occurred when menses have ceased for an entire year
- No equivalent to menopause in males
 - Males continue to produce sperm well into eighth decade of life, though numbers and motility decrease

© 2013 Pearson Education, Inc.

Menopause

- Declining estrogen levels \rightarrow
 - Atrophy of reproductive organs and breasts
 - Irritability and depression in some
 - Hot flashes as skin blood vessels undergo intense vasodilation
 - Gradual thinning of skin and bone loss
 - Increased total blood cholesterol levels and falling HDL

Menopause

- Treatment with estrogen-progesterone preparations given for years
 - Women's Health Initiative research reported increased risk of heart disease (51%), invasive breast cancer (24%), stroke (31%), dementia (risk doubled)
 - Smallest does for shortest time alright to reduce symptoms if no breast cancer or mutated BRCA gene

© 2013 Pearson Education, Inc.

Sperm

- Major regions
 - Head genetic region; nucleus and helmetlike acrosome containing hydrolytic enzymes that enable sperm to penetrate egg
 - Midpiece metabolic region; mitochondria → ATP to move tail
 - Tail locomotor region; flagellum

© 2013 Pearson Education, Inc.

© 2013 Pearson Education, Inc.

Role of Sustentocytes

- Large supporting cells (Sertoli cells)
 - Extend through wall of tubule and surround developing cells
 - Provide nutrients and signals to dividing cells
 - Move cells along to lumen
 - Secrete testicular fluid into lumen for sperm transport
 - Phagocytize faulty germ cells and excess cytoplasm
 - Produce chemical mediators to regulate spermatogenesis

Mechanism and Effects of Testosterone Activity

- Testosterone
 - Synthesized from cholesterol
 - Transformed to exert its effects on some target cells
 - Dihydrotestosterone (DHT) in prostate
 - · Estradiol in some neurons in brain

© 2013 Pearson Education, Inc.

Ovaries

- · Held in place by several ligaments
 - Ovarian ligament anchors ovary medially to uterus
 - Suspensory ligament anchors ovary laterally to pelvic wall
 - Mesovarium suspends ovary
- Suspensory ligament and mesovarium part of broad ligament – supports uterine tubes, uterus, and vagina

Breast Cancer: Diagnosis

- Early detection via self-examination and mammography
 - X-ray examination

© 2013 Pearson Education, Inc

© 2013 Pearson Education, Inc.

- American Cancer Society recommends screening every year for women 40 and over
- U.S. Prevention Services Task Force on Breast Cancer Screening recommends 50 and over

© 2013 Pearson Education, Inc.

Breast Cancer: Treatment

- Treatment depends upon characteristics of lesion
 - Radiation; chemotherapy; surgery, often followed by radiation or chemotherapy to destroy stray cells
 - Drugs for estrogen-responsive cancers
 - Trastuzumab for aggressive cancer cells
 - Tamoxifen improves outcome for premenopausal women with early- or late-stage
 - Letrozole reduces recurrence

Developmental Aspects: Determination of Genetic Sex

- Of 46 chromosomes in fertilized egg, two (one pair) are sex chromosomes
- Two sex chromosomes X chromosome (large); Y chromosome (quite small)
- Females are XX; each ovum always has an X chromosome
- Males are XY, so ~50% of sperm contain X, ~50% contain Y

© 2013 Pearson Education, Inc.

30

Developmental Aspects: Determination of Genetic Sex

- X egg + X sperm \rightarrow XX (female offspring)
- X egg + Y sperm → XY (male offspring)
- The **SRY gene** on Y chromosome initiates testes development and maleness

Developmental Aspects: Sexual Differentiation

- Sexually indifferent stage
 - Gonads begin development in fifth week as gonadal ridges
 - Paramesonephric (Müllerian) ducts (future female ducts) form lateral to mesonephric (Wolffian) ducts (future male ducts); sexually indifferent stage embryo could develop into male or female
 - Primordial germ cells migrate to gonadal ridges to provide germ cells destined to become spermatogonia or oogonia
- Gonads begin development in seventh week in males, eighth week in females

© 2013 Pearson Education, Inc.

Developmental Aspects: Development of External Genitalia

- Genital tubercle → penis of male; clitoris of female
- Urethral fold → spongy urethra of male; labia minora of female
- Labioscrotal swellings → scrotum of male: labia majora of female
- If testosterone absent, all embryos develop into females

© 2013 Pearson Education, Inc.